



PATIENT

Kiki McDermott

SPECIES

Canine

BREED

Chihuahua

SEX

FS

AGE

13 years

WEIGHT

10.2lbs

INTERPRETED BY

Maggie Machen Lamy,
DVM, DACVIM
(Cardiology)

IMAGING PERFORMED BY

Amanda Lacey-Crook

HOSPITAL NAME

River's Edge PMC

REFERRING VET

Dr. Wilkinson

INVOICE

22172

DATE

2/21/22

PRESENTING CLINICAL SIGNS

History: History of CHF diagnosed March 2021. P presents today for slowly worsening condition. PE - rare crackles/wheezes. Left sided grade 5/6 murmur. P is currently on Spironolactone, Sildenafil, Pimobendan
Abnormal PE/Chem/CBC/UA Results: 2/21/22 - ALKP 481 (H), previously elevated BUN - wnl
ECG report IDEXX: NSR 169bpm

RADIOGRAPHIC FINDINGS *NOTE: Images submitted for supplemental cardiac information only.
Left-sided cardiomegaly. Equivocal for CHF.

ECHOCARDIOGRAM FINDINGS

2D, m-mode, color flow and doppler imaging is available. The mitral valve is diffusely thickened with mild prolapse into the left atrial lumen. There is severe mitral regurgitation present. There is severe left atrial enlargement. There is mild left ventricular dilation. Left ventricular systolic function is hyperdynamic. There is normal systolic flow velocity across the aortic valve. The aortic valve appears trileaflet with normal mobility. No aortic insufficiency. The main pulmonary artery is mildly dilated. Mild right atrial and right ventricular dilation. Mild right ventricular hypertrophy. The tricuspid valve is thickened with moderate tricuspid regurgitation. The tricuspid regurgitant velocity is elevated. No pericardial/pleural effusion or cardiac masses are seen.

CARDIAC CHART

CANINE CARDIAC PARAMETERS	MR VMAX (m/s)	TR VMAX (m/s)	LA/AO (Boon method)	LA/AO (Heart Base; Swe)	FS (%)	EF (%)	EPSS (cm)
NORMAL PARAMETER	4.5-5.5	<2.7	1.3	<1.6	28-40	40-100	<0.6
PATIENT	5.7	4.6	2.5	2.8	35	65	NM
CANINE CARDIAC PARAMETERS	HR (BPM)	AV VMAX (m/s)	PV MAX (m/s)	BODY WEIGHT (kg)	LA 2D short axis Base view (cm)	LVIDd Avg; 2D and m-mode short axis (cm)	LVIDs Avg; 2D and m-mode short axis (cm)
NORMAL PARAMETER	50-100	0.7-1.7	0.7-1.6	BELOW	BELOW	BELOW	BELOW
PATIENT	NM	1.7	1.8	5	3.1	4.1	2.6
*Normal chamber parameters expressed as a mean value (SD)				3	1.27 (5.3)	2.46 (2.46)	1.36 (5.5)
BODY WEIGHT DEPENDENT PARAMETERS				5	1.40 (4.5)	2.74 (5.2)	1.60 (4.7)
<i>*Note: All measurements based upon multi-modal images and methods. An average value is reported.</i>				10	1.50 (3.8)	3.27 (3.5)	2.06 (3.1)
				15	1.83 (2.0)	3.71 (2.4)	2.43 (2.1)
				20	2.02 (1.9)	4.14 (2.2)	2.80 (2.0)
				25	2.18 (2.4)	4.48 (2.9)	3.10 (2.5)
				30	2.33 (3.3)	4.83 (3.9)	3.39 (3.4)
				35	2.48 (4.3)	5.17 (5.0)	3.69 (4.5)
				40	2.62 (5.2)	5.48 (6.1)	3.96 (5.4)
				50	2.88 (7.1)	6.07 (8.3)	4.46 (7.4)

Adapted from June Boon, Veterinary Echocardiography, 1998
Rishniw M and Hollis NE, J Vet Intern Med 2000; 14:429-435
Hansson et al, Vet Rad and Ultrasound 2002
Bonagura et al. Echocardiography: principles of interpretation, Vet Clin North Am 15:1177, 1995



PATIENT

Kiki McDermott

SPECIES

Canine

BREED

Chihuahua

SEX

FS

AGE

13 years

WEIGHT

10.2lbs

INTERPRETED BY

Maggie Machen Lamy,
DVM, DACVIM
(Cardiology)

IMAGING PERFORMED BY

Amanda Lacey-Crook

HOSPITAL NAME

River's Edge PMC

REFERRING VET

Dr. Wilkinson

INVOICE

22172

DATE

2/21/22

INTERPRETATION OF THE FINDINGS & FURTHER RECOMMENDATIONS

The cause of the murmur is chronic degenerative valve disease causing severe mitral and moderate tricuspid regurgitation. Severe left atrial and ventricular enlargement indicate the risk for spontaneous congestive heart failure is high. There is also concurrent significant pulmonary hypertension, which may indicate underlying pulmonary pathology as well. Compared to the prior study, both the PAH and left-sided volume overload has worsened comparatively.

Given these findings, alteration to the medications is recommended as below including low dose Lasix. This patient is at high risk for decompensation, even without obvious edema on CXR. The clinical complaints are not specific in the history, and additional respiratory therapy may be indicated. Pending response to diuretic and supportive cardiac therapy, cough suppression (hydrocodone up to q4-6 hours) may also be helpful for QOL. Monitoring of sleeping breathing rates is recommended as the best way to screen for CHF at home.

The average survival of canine patients with this severity of disease and concern for CHF is 8-9 months on medications, however they generally are able to maintain a good quality of life. Going forward the risk will remain high for CHF (right or left-sided), development of arrhythmias/syncope and/or sudden death, and close monitoring is advised.

Elective anesthesia is not advised.

Omega fatty acid supplementation and mild salt restriction may also be of some long-term benefit. Monitor for development of a worsening cough, labored breathing, abdominal distention, exercise intolerance or collapse episodes. Monitoring of sleeping breathing rates is the best way to assess for development of cardiogenic edema going forward.

PLAN

Administer Lasix 1-2mg/kg PO q12h. Administer Pimobendan 0.3mg/kg PO q12h. Administer spironolactone 12.5mg PO q12h. Administer Sildenafil 1-2mg/kg PO q8h. If indicated, consider hydrocodone with homatropine, .2-.4mg tabs, PO up to q4-6 hours PRN. Pending BP >130mmHg, consider ACEI 0.5mg/kg PO q12h. Depending on clinical signs (not specified), further respiratory treatment may also be indicated.

A renal panel is recommended in 10-14 days to ensure tolerance of medications, then every 3-4 months lifelong.

A recheck echocardiogram is recommended in 4-6 months to screen for progression, sooner if clinical signs arise/persist.

IMAGES





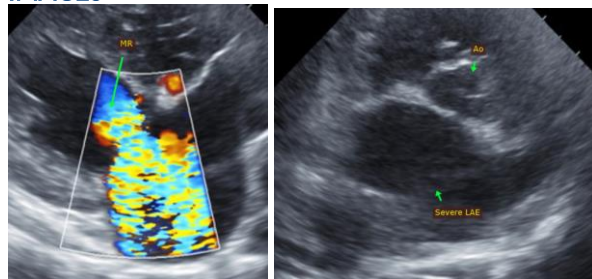

PATIENT

Kiki McDermott

The information and recommendations provided are based on the images presented by the referring veterinarian. No evaluation can be communicated regarding pathology that was not visible in the image/video clips provided.

SPECIES

Canine

Thank you for this referral. This report was generated using transcription software, and minor dictation errors may be present. If the clinical or image interpretation does not parallel your findings or if I can be of any further assistance please contact me.

BREED

Chihuahua

Maggie Machen Lamy, DVM
Diplomate of the American College of Veterinary Internal Medicine (Cardiology)
info@sonopath.com

SEX

FS

AGE

13 years

WEIGHT

10.2lbs

INTERPRETED BY

Maggie Machen Lamy,
DVM, DACVIM
(Cardiology)

**IMAGING
PERFORMED BY**

Amanda Lacey-
Crook

HOSPITAL NAME

River's Edge PMC

REFERRING VET

Dr. Wilkinson

INVOICE

22172

DATE

2/21/22